# XEN-augmented Baerveldt Failure: Three Different Revision Approaches for Pediatric Patients

Patrícia José<sup>1</sup>, Luís Abegão Pinto<sup>2</sup>, Filipa Jorge Teixeira<sup>3</sup>

## ABSTRACT

Aim and objective: Report three different solutions in case of XEN-augmented Baerveldt fails.

**Background:** Drainage devices have been used for refractory pediatric glaucoma. To avoid early hypotony and corneal damage, Mermoud et al. introduced the augmentation of a XEN implant with a Baerveldt tube. In some cases, this technique fails to lead to a high intraocular pressure (IOP) and surgical revision.

**Case description:** Three cases of children with this combined implant needed surgical revision due to high IOP. Three different approaches were performed: XEN replacement in one case, stretching the Baerveldt's tube into the anterior chamber (AC) in the second case, and explant of the device followed by an implant of a new Baerveldt-250 in the same quadrant in the third case. Successful control of IOP (>18 mm Hg) was achieved in all patients under no topical treatment.

**Conclusion:** Despite the attractiveness of the XEN-augmented Baerveldt implant in refractory pediatric glaucoma as an alternative to conventional surgery, we have to learn how to deal with failures. Three different approaches are presented with good short-term results. The long-term efficacy is yet to be assessed.

Clinical significance: Describe three possible options when faced with a need for surgical revision in XEN-augmented Baerveldt implant.

Keywords: Baerveldt tube, Case review, Childhood glaucoma, XEN implant.

Journal of Current Glaucoma Practice (2021): 10.5005/jp-journals-10078-1307

## BACKGROUND

Glaucoma drainage devices (GDD) are an attractive option for secondary childhood glaucoma which poorly respond to angle surgery.<sup>1,2</sup> The Baerveldt glaucoma implant (BGI, Johnson & Johnson Vision, New Jersey, United States) is a non-valved device, which may provide slightly better long-term intraocular pressure (IOP) control but with more short-term complications, in comparison to other GDD.<sup>1,3,4</sup> Recently, a new technique was developed to combine the XEN gel stent (Allergan, Dublin, Ireland) inserted ab externo in the anterior chamber (AC) connected to the Baerveldt tube in the subconjunctival space. The XEN acts as a flow restrictor because of its thinner internal lumen diameter (45  $\mu$ m) compared with the BGI (300  $\mu$ m).<sup>5</sup> The XEN-augmented Baerveldt technique hypothetically minimizes two potential complications associated with BGI (early hypotony and late corneal decompensation). To date, only one small case series (10 patients) was published using this technique for pediatric patients with a short follow-up time (median 13 months).<sup>6</sup>

The present small case series describes three different approaches when XEN-augmented Baerveldt revision is required due to high IOP.

# **CASE DESCRIPTIONS**

Three pediatric glaucoma patients with XEN-augmented Baerveldt implantation were submitted to surgical revision, due to uncontrolled IOP, after a mean of  $14 \pm 4.6$  months (9–18 months).

#### Case 1 (XEN Replacement)

A 17-year-old Caucasian girl with bilateral uveitic glaucoma secondary to juvenile idiopathic arthritis, under treatment with adalimumab and mycophenolate mofetil. In the right eye, there was

<sup>1,3</sup>Department of Ophthalmology, Centro Hospitalar Universitário Lisboa Norte, Hospital Santa Maria, Lisboa, Portugal; Ophthalmology University Clinic, Faculdade de Medicina, Universidade de Lisboa, Lisboa, Portugal

<sup>2</sup>Department of Ophthalmology, Centro Hospitalar Universitário Lisboa Norte, Hospital Santa Maria, Lisboa, Portugal; Ophthalmology University Clinic, Faculdade de Medicina, Universidade de Lisboa, Lisboa, Portugal; Vision Sciences Study Center, Faculdade de Medicina, Universidade de Lisboa, Lisboa, Portugal

**Corresponding Author:** Patrícia José, Department of Ophthalmology, Centro Hospitalar Universitário Lisboa Norte, Hospital Santa Maria, Lisboa, Portugal; Ophthalmology University Clinic, Faculdade de Medicina, Universidade de Lisboa, Lisboa, Portugal, Phone: +351217805000, e-mail: patricialopes1@campus.ul.pt

How to cite this article: José P, Abegão Pinto L, Teixeira FJ. XENaugmented Baerveldt Failure: Three Different Revision Approaches for Pediatric Patients. J Curr Glaucoma Pract 2021;15(2):96–98.

#### Source of support: Nil Conflict of interest: None

a history of multiple surgeries (cataract surgery, trabeculectomy with multiple revisions, two Ahmed tube implantations and explantations, and cyclodestructive procedures). In the left eye, the patient had been eviscerated years ago (due to a painful blind eye). The best correct visual acuity (BCVA) was 20/60 and IOP was 24 mm Hg under maximum therapy (latanoprost, brimonidine/ timolol, and acetazolamide). Therefore, new tube implantation was planned. XEN-augmented Baerveldt was implanted in the superotemporal quadrant, using the technique described by Mermoud et al.<sup>5</sup> Intraocular pressure remained controlled with no topical medication during 18 months when it started to rise again

© Jaypee Brothers Medical Publishers. 2021 Open Access This article is distributed under the terms of the Creative Commons Attribution 4.0 International License (https://creativecommons.org/licenses/by-nc/4.0/), which permits unrestricted use, distribution, and non-commercial reproduction in any medium, provided you give appropriate credit to the original author(s) and the source, provide a link to the Creative Commons license, and indicate if changes were made. The Creative Commons Public Domain Dedication waiver (http://creativecommons.org/publicdomain/zero/1.0/) applies to the data made available in this article, unless otherwise stated.

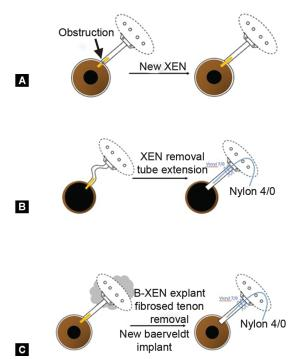

**Figs 1A to C:** XEN-augmented Baerveldt surgical revision: (A) Case 1; (B) Case 2; (C) Case 3

with no response to maximum medical therapy. Surgical revision was undertaken (Fig. 1A). During the procedure, XEN obstruction was detected, confirmed by trypan blue with a technique described elsewhere<sup>7</sup> and XEN was replaced with a new one. At last follow-up, after 16 months after revision, BCVA was 20/25, anterior persistent uveitis was controlled with immunosuppressive therapy, and IOP was 12 mm Hg with no topical medication.

#### Case 2 (Stretching the Baerveldt Tube)

A 9-year-old Caucasian girl with bilateral glaucoma secondary to aniridia with nystagmus and BCVA 20/80 in both eyes. Owing to uncontrolled IOP (40 mm Hg under latanoprost, brinzolamide/ timolol and acetazolamide), surgery was planned. The patient was submitted to XEN combined Baerveldt implant in the left eye. Five months later, due to elevated IOP, bleb revision was conducted, but with limited success. However, as IOP remained above 20 mm Hg with maximum topical therapy, a full surgical revision was planned (Fig. 1B). The XEN stent was removed and the kinked Baerveldt tube stretched into the AC [technique described by Grehn et al.<sup>6</sup> which implies a non-linear tube path to accommodate for ocular growth if needed]. After 15 months' follow-up, IOP was controlled (12 mm Hg) under no medication.

#### Case 3 (Implant of a New Baerveldt)

A 2-year-old Caucasian girl with bilateral congenital glaucoma secondary to Peters anomaly type I. The patient had previously undergone rigid-probe trabeculotomies (180° superior and inferior) and cyclodestruction with a diode laser. Intraocular pressure remained elevated, so XEN-augmented Baerveldt implantation was undertaken in the left eye, with good IOP control for 8 months. Due to a new raise of IOP, with no response to maximum medical therapy, further diode cyclodestruction was performed. No improvement was verified; the surgical revision was undertaken (Fig. 1C). During surgery, subconjunctival scarred tissue over the plate was removed

and as tube was too short to be extended into the AC, we proceeded to Baerveldt and XEN explant and implantation of a new BGI-250 in the same quadrant. Nylon 4/0 suture inside the tube and vicryl 7/0 around the tube were used for flow restriction. At last follow-up, after 9 months, IOP was 10 mm Hg with no therapy.

### DISCUSSION

Resorting to the XEN-augmented Baerveldt technique must be taken with caution and after balancing the attractiveness of the procedure regarding its theoretical advantages with the lack of long-term data. As with any new technique, after surgeons attempt to start these surgeries are yet to define the optimal way to solve its complications.<sup>8</sup> In these case reports, surgical revision consisted of three different approaches: only replacing the XEN; removing the XEN, and extending the Baerveldt's tube into the AC; explant of XEN-augmented Baerveldt and implant a new BGI. Any of the three solutions were revealed to be effective in controlling IOP and no other medications were necessary during  $14 \pm 4.6$  months of follow-up.

Although the XEN is very malleable and easy to insert, it is also very fragile, easily deformed, and even broken. Moreover, the XEN is made from porcine collagen, which might possibly induce a stronger inflammatory response, in comparison to the silicone of the Baerveldt tube. In cases 1 and 2, XEN was obstructed and damaged. In the first case, we also hypothesized that as it was a uveitic patient, inflammatory cells might get collected in the XEN and led to an obstruction. Hence, XEN replacement seemed to be the best option, less costly and with few trauma-inducing little ocular inflammation. Arad et al.<sup>6</sup> used the same management in the obstruction XEN cases. In the second case, as the Baerveldt tube was originally placed with a lateral kink (so if the eye grew, straightening the tube segment could accommodate for those extra mm and preclude the need to replace the GDD in its entirety), it was possible to remove the XEN and stretched the Baerveldt's tube in AC. Surgical lengthening seems a cost-effective option, as it avoids more invasive procedures or the uncertainty of the duration of a second XEN implant and has shown good results.<sup>6</sup> Finally, when the plate itself is firmly encapsulated by a dense fibrotic tissue creating a high resistance (third case), none of the above options are possible. In such cases, a new GDD was implanted after the removal of the original one. This solution should be avoided whenever possible because it is more invasive, costly, and probably a new surgical intervention will be needed to remove the stent.

## CONCLUSION

Among GDD, XEN-augmented Baerveldt implantation is an additional option for the treatment of refractory pediatric glaucoma. Despite some literature reports proving an advantage in controlling IOP and no safety concerns during the critical early postoperative, as a filtering procedure, it is bound to eventually have failures. Our report aims to help the Baerveldt-XEN surgeons when faced with the need to act.

## **C**LINICAL **S**IGNIFICANCE

In these case series, the combined technique XEN-augmented Baerveldt was used for the treatment of pediatric glaucoma patients. We describe three possible options when faced with a need for surgical revision, adapted to each situation. Short-term results seem promising in all approaches.

## REFERENCES

- 1. Papadopoulos M, Edmundus B, Fenerty C, et al. Childhood glaucoma surgery in the 21st century. Eye 2014;28(8):931–943. DOI: 10.1038/ eye.2014.140.
- 2. Weinreb RN, Grajewski A, Papadopoulos M, et al., Childhood Glaucoma: Consensus Series 9 World Glaucoma Association. In 2013.
- 3. Rolim de Moura C, Fraser-Bell S, Stout A, et al. Experience with the Baerveldt glaucoma implant in the management of pediatric glaucoma. Am J Ophthalmol 2005;139(5):847-854. DOI:10.1016/j. ajo.2004.12.028.
- 4. Budenz DL, Barton K, Gedde SJ, et al. Five-year treatment outcomes in the Ahmed Baerveldt comparison study. Ophthalmology 2015;122(2):308–316. DOI: 10.1016/j.ophtha.2014.08.043.
- D'Alessandro E, Guidotti JM, Mansouri K, et al. XEN-augmented Baerveldt: a new surgical technique for refractory glaucoma. J Glaucoma 2017;26(2):e90–e92. DOI: 10.1097/IJG.00000000000562.
- Arad T, Hoffmann EM, Prokosch-Willing V, et al. XEN-augmented Baerveldt implantation for refractory childhood glaucoma: a retrospective case series. J Glaucoma 2019;28(11):1015–1018. DOI: 10.1097/IJG.000000000001356.
- Sousa DC, Leal I, Abegão Pinto L. XEN gel stent obstruction: test for patency. Ophthalmol Glaucoma 2018;1(1):81. DOI: 10.1016/j. ogla.2018.04.001.
- Sng CCA, Wang J, Barton K. Caution in using the XEN-augmented Baerveldt surgical technique. J Glaucoma 2017;26(11):e257. DOI: 10.1097/IJG.00000000000637.

