



Effect of Topical Calcium Channel Blockers on Intraocular Pressure in Steroid-induced Glaucoma

¹Sunil Ganekal, ²Syriil Dorairaj, ³Vishal Jhanji, ⁴Krishnaprasad Kudlu

ABSTRACT

Purpose: To evaluate the effect of 0.125% verapamil and 0.5% diltiazem eye drops on intraocular pressure (IOP) in steroid-induced glaucoma in rabbit eyes.

Methods: A total of 18 rabbits with steroid-induced glaucoma were divided into three groups (A, B and C; n = 6 each). Right eyes in groups A, B and C received 0.5% diltiazem, 0.125% verapamil and 0.5% timolol eye drops twice daily for 12 days, respectively; whereas, left eyes received distilled water. IOP was measured with Tono-pen XL at baseline, day 4, day 8, and day 12 of treatment.

Results: Both 0.5% diltiazem and 0.125% verapamil eye drops significantly reduced IOP compared to control eyes ($p < 0.05$). Reduction of IOP by 0.5% diltiazem, 0.125% verapamil eye drops were comparable to 0.5% timolol. No surface toxicity or systemic side effects were noted during the study period.

Conclusion: Calcium channel blockers, verapamil, and diltiazem significantly reduced IOP in rabbit eyes. This group of drugs may have a potential role in treatment of glaucoma

Keywords: Calcium channel blockers, Intraocular pressure, Steroid-induced glaucoma.

How to cite this article: Ganekal S, Dorairaj S, Jhanji V, Kudlu K. Effect of Topical Calcium Channel Blockers on Intraocular Pressure in Steroid-induced Glaucoma. *J Current Glau Prac* 2014;8(1):15-19.

Source of support: Nil

Conflict of interest: None

INTRODUCTION

Glaucoma is second leading cause of blindness worldwide.¹ Characterized by progressive degeneration of retinal ganglion cells and optic nerve fibers, leading to gradual deterioration of visual field. If untreated, it can lead to irreversible blindness.²

In most of the cases, glaucoma is associated with high intraocular pressure (IOP). Prophylactic medical reduction of IOP reduces the risk of progression to glaucoma from ~10 to 5%.³ There is a constant search for newer drugs that can lower the IOP and therefore possibly retard the progression of glaucomatous optic nerve damage.

Calcium is an important intracellular messenger and Ca^{2+} influx could have several effects on aqueous humor dynamics, including hydrostatic component, ciliary perfusion and osmotic component.⁴ Calcium channel blockers (CCBs), which are commonly used for the treatment of hypertension and coronary vascular disease, reduce the tone of blood vessels by inhibiting Ca^{2+} influx, causing vasodilation and increasing regional blood flow in several organs including the optic nerve head.⁵⁻¹⁰

Calcium channel blockers may also inhibit the synthesis of extracellular matrix collagen protein, suggesting beneficial effect in glaucoma.¹³ CCBs cause relaxation of trabecular meshwork cells by inhibition of L-type channels which increases outflow facility of aqueous humor. The perfusion studies in dissected human eyes showed dose-related increase in outflow facility after verapamil administration.^{11,12}

In the present study, we investigated the ocular hypotensive role of CCBs in rabbit eyes.

METHODS

The holding and experimental protocols were conducted in accordance with the Association for Research in Vision and Ophthalmology Statement for the Use of Animals in Ophthalmic and Vision Research. The study protocol was approved by the ethics committee of JJM Medical College, Karnataka. A total of 18 albino rabbits (aged 3-4 months) of either sex weighing 1.5 to 2.5 kg were used in this study. The rabbits were inbred in the central animal house under suitable conditions of housing, temperature, ventilation and nutrition. All IOP measurements were obtained with Tono-pen XL (Reichert Technologies) after anesthetizing the rabbits with 5 mg/ml intravenous midazolam given in dose of 0.5 to 1 mg/kg through marginal ear vein. In addition, topical anesthesia in the form of lignocaine hydrochloride was used before each IOP measurements. An average of three IOP readings was used. Ocular hypertension was induced by bilateral instillation 1% prednisolone acetate eye drops twice a day for a period of 40 days. IOP measurements were

^{1,3}Assistant Professor, ²Associate Professor, ⁴Medical Director

¹Department of Ophthalmology, JJM Medical College Davangere, Karnataka, India

²Department of Ophthalmology, Mayo Clinic, Jacksonville Florida, USA

³Department of Ophthalmology and Visual Sciences, Chinese University of Hong Kong, Hong Kong

⁴Department of Ophthalmology, Prasad Nethralaya, Udupi Karnataka, India

Corresponding Author: Sunil Ganekal, Assistant Professor Department of Ophthalmology, JJM Medical College, Davangere Karnataka, India, Phone: 91-8192220088, Fax: 91-8192220088 e-mail: drgsunil@yahoo.com

obtained before and after treatment with topical corticosteroid eye drops. Subsequently, the rabbits were divided into three groups and all right eyes in each group received twice daily diltiazem 0.5% eye drops (group A; n = 6) or verapamil 0.125% eye drops (group B; n = 6) or timolol maleate 0.5% eye drops (group C; n = 6) twice daily for 12 days. Sterile distilled water was used twice daily in all left eyes. Diltiazem 0.5% eye drops were prepared by diluting injection diltiazem 25 mg/ml with distilled water upto a concentration of 5 mg/ml. Verapamil 0.125% eye drops were prepared by diluting injection verapamil 2.5 mg/ml with distilled water to a concentration of 1.25 mg/ml.

IOP was measured in both eyes before instilling these drugs and on every 4th day till the end of 12 days of treatment period.

Statistical Analysis

Results were expressed as mean ± SD and percentage changes wherever required. Intragroup comparisons were

performed using the t-test. One-way analysis of variance was used for multiple group comparisons followed by post hoc Tukey's test for group-wise comparisons. A 'p' value of 0.05 or less was considered for statistical significance.

RESULTS

Mean basal IOP increased in all three groups after 40 days of twice daily treatment with 1% prednisolone acetate eye drops (Tables 1 to 3). All groups were comparable in terms of pre- and postcorticosteroid treatment ($p > 0.05$). Group A (diltiazem 0.5%) eyes did not show any statistically significant reduction in the IOP in the left eyes (controls) up to day 12. However, the IOP reduced in the right eyes (treatment) starting from day 4 as shown in Figure 1. There was a statistically significant difference in the mean IOP treatment and control eyes in group A ($p = 0.0153$). The control eyes in group B did not show a significant reduction in the IOP over the study period. The treatment eyes showed a significant reduction in the mean IOP level on days 4, 8 and 12

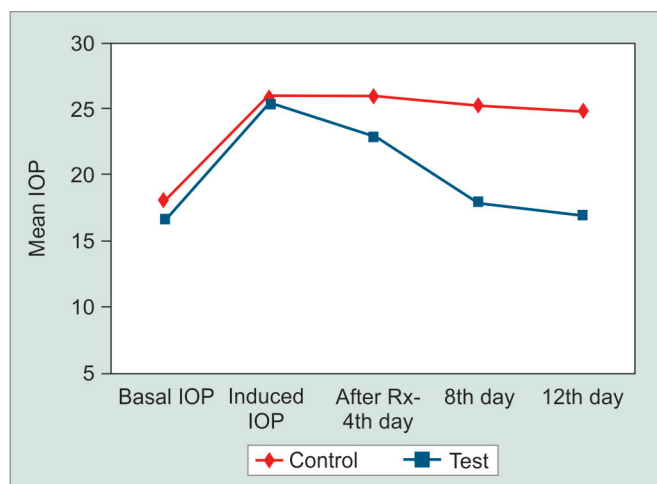

Fig. 1: Intraocular pressure changes in treatment and control eyes during study period in 0.5% diltiazem treated rabbits (group A)

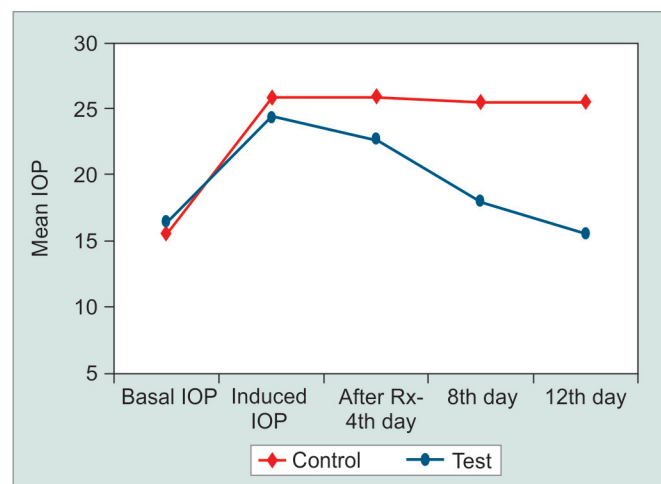

Fig. 2: Intraocular pressure changes in treatment and control eyes during study period in 0.125% verapamil treated rabbits (group B)

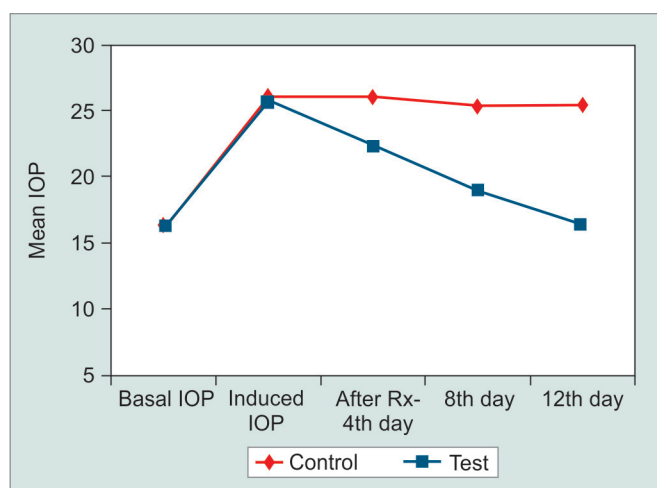

Fig. 3: Intraocular pressure changes in treatment and control eyes during study period in 0.5% timolol treated rabbits

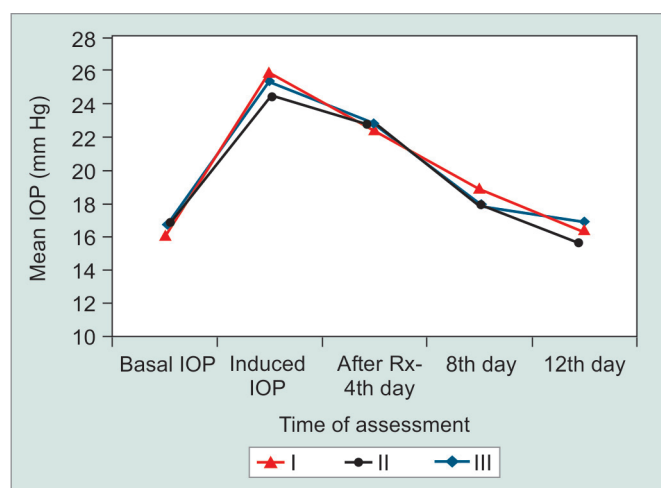

Fig. 4: Comparison of intraocular pressure changes in right (treatment) eyes in I-0.5% diltiazem, II-0.125% verapamil and III-0.5% timolol-treated rabbits during study period

Effect of Topical Calcium Channel Blockers on Intraocular Pressure in Steroid-induced Glaucoma

Table 1: Mean basal, post-topical corticosteroid and post-topical diltiazem treatment intraocular pressure in group A rabbits

	Baseline	After corticosteroid	Day 4	Day 8	Day 12
OD diltiazem	16.4 ± 1.4	25.5 ± 1.6	22.9 ± 1.7	17.9 ± 1.3	16.9 ± 1.1
OS control	18.0 ± 2.3	25.9 ± 1.9	25.9 ± 1.9	25.2 ± 1.7	24.8 ± 1.7

Table 2: Mean basal, post-topical corticosteroid and post-topical verapamil treatment intraocular pressure in group B rabbits

	Baseline	After corticosteroid	Day 4	Day 8	Day 12
OD verapamil	16.4 ± 1.4	24.5 ± 1.0	22.7 ± 1.3	18.0 ± 2.3	15.5 ± 1.4
OS control	15.5 ± 1.4	25.9 ± 1.9	25.9 ± 1.9	25.5 ± 1.6	25.5 ± 1.6

Table 3: Mean basal, post-topical corticosteroid and post-topical timolol treatment intraocular pressure in group C rabbits

	Baseline	After corticosteroid	Day 4	Day 8	Day 12
OD timolol	16.0 ± 1.5	22.4 ± 1.9	22.4 ± 1.9	19.0 ± 1.8	16.4 ± 1.4
OS control	16.4 ± 1.4	26.2 ± 2.1	26.2 ± 2.1	25.5 ± 1.6	25.5 ± 1.6

($p = 0.0171$) (Fig. 2). Similar results were obtained in the treatment and control eyes of group C ($p = 0.0192$) (Fig. 3). Further, there was no statically significant difference in the IOP lowering effect of all three drugs (post hoc Tukey's test) (Fig. 4). During the study period, no ocular surface toxicity or systemic side effects were noted in any of the rabbits.

DISCUSSION

Most of the previous studies have employed normal/low tension glaucoma animal models to demonstrate the effects of topical CCBs on IOP. In the present study, we demonstrated a reduction in corticosteroid-induced ocular hypertension with topical calcium channel blocking drugs. The hypotensive effect was comparable to that of topical timolol eye drops.¹³

Calcium channel blockers alter the intracellular calcium concentration by modifying calcium flux across cell membranes and affect various intracellular signaling processes.^{14,15} Lipid soluble CCBs act at the central nervous system level, whereas water soluble CCBs act mainly on the cornea and optic nerve.¹⁶ It is also known that calcium influx is the terminal step in axonal death in the glutamate pathway. The ability to block calcium influx can, therefore, produce a neuroprotective benefit.¹⁷ Furthermore, CCBs can improve ocular blood flow through inhibition of endothelin-1.¹⁸⁻²¹ Despite this, the effect of CCBs on IOP remains controversial.²²⁻²⁷

Calcium influx could have several effects on aqueous humor dynamics, including a hydrostatic component caused by an effect on arterial blood pressure and ciliary body perfusion, and an osmotic component caused by an effect on the active secretion of sodium, calcium and other ions by ciliary epithelium.²⁸ Recent reports have addressed the effect of CCBs on ocular blood flow. Using laser Doppler velocimetry and flowmetry in cats, Harino et al demonstrated increased optic nerve head blood flow following administration of

intravenous nicardipine.²⁹ Netland et al utilized color Doppler ultrasound analysis and found that topical verapamil may decrease the vascular resistance in ocular blood vessels.²⁶

Favorable effects of CCBs on visual field defects as well as contrast sensitivity have also been reported.²⁹⁻³¹ Verapamil tends to block both activated and inactivated L-type calcium channels. It has also been shown to improve the blood supply in rabbit eyes with experimental glaucoma acting as vasodilator and improving the outflow facility.³² Diltiazem, on the contrary, has been shown to produce relaxation of serotonin-induced contraction of bovine ophthalmic artery primarily by inhibiting the Ca^{2+} influx.³³ It was shown to exhibit a long lasting and dose-related effect on IOP.³⁴ CCBs may, therefore, play a potential role in relaxing the retinal, long posterior ciliary, and ophthalmociliary arteries to improve the ocular circulation in vascular diseases in which considerable vascular tone is present.³⁵ Santafe et al reported that CCBs decrease aqueous humor secretion in addition to causing a slight but significant reduction in tomographic outflow facility.³⁴ Also, the outflow of aqueous humor influenced by episcleral venous pressure may be directly affected by calcium inhibition. Verapamil may interfere with gap junctions between nonpigmented and pigmented ciliary epithelial cells altering cellular permeability of the ciliary epithelium and thus inhibiting normal aqueous humor formation.^{34,36} It may also alter the cyclic adenosine monophosphate content in ciliary epithelial cells, thereby affecting IOP through a decrease in aqueous humor formation, or an increase in outflow facility.³⁷

Lowering of IOP by verapamil and diltiazem may be due to inhibition of the intracellular uptake of calcium by inactivating the inner phosphorylation-dependent calcium gate of the cellular membrane.¹⁰ It is known that trabecular meshwork cells have contractile properties, which may be influenced by Ca^{2+} influx through voltage-dependent L-type

Ca²⁺ channels. These agents cause relaxation of trabecular meshwork cells and increase the outflow facility. The perfusion studies in dissected human eyes showed dose-related increase in outflow facility after verapamil administration.³⁸

Calcium channel blockers cause vasodilatation and reduce vascular resistance, increase the capillary blood speed in the optic nerve head, this make them to be possible drugs useful in the treatment of low-tension glaucoma.¹⁰ The results of our study match the earlier reports that showed that topical application of verapamil and diltiazem effectively lowered IOP in a dose-related fashion.^{24,34}

Topical verapamil has also been shown to reduce IOP in humans.^{7,26,39} A single topical application of 0.125% verapamil prompted a 3 to 4 mm Hg IOP decrease in 12 ocular hypertensive patients that lasted up to 10 hours,⁷ whereas a slight reduction (≈ 1.5 mm Hg) was noted in normal volunteers.²⁶ After topical application of 0.125% verapamil for 2 weeks, a 7.0 ± 2.9 mm Hg decrease in IOP has been measured in ocular hypertensive subjects.⁸

Our study highlights the potential role of CCBs in management of corticosteroid-induced glaucoma in rabbit eyes. CCBs were comparable with commonly used beta blocker drug. Nevertheless, further studies are needed to replicate the ocular effects of CCBs in humans and determine their potential clinical use in glaucoma patients.

REFERENCES

- Kumarasamy NA, Lam FS, Wang AL, Theoharides TC. Glaucoma: current and developing concepts of inflammation, pathogenesis and treatment. *Eur J Inflamm* 2006 Oct;4(3):129-137.
- Resnikoff S, Pascolini D, Etya'ale D, Kocur I, Pararajasegaram R, Pokharel GP, Mariotti SP. Global data on visual impairment in the year 2002. *Bull World Health Organ* 2004 Nov;82(11):844-851.
- Kass MA, Heuer DK, Higginbotham EJ, Johnson CA, Keltner JL, Miller JP, Parrish RK 2nd, Wilson MR, Gordon MO. The Ocular Hypertension Treatment Study: a randomized trial determines that topical ocular hypotensive medication delays or prevents the onset of primary open-angle glaucoma. *Arch Ophthalmol* 2002 Jun;120(6):701-713.
- Hof RP. Calcium antagonist and peripheral circulation: differences and similarities between PY 108-068, nifedipine, verapamil and diltiazem. *Br J Pharmacol* 1983 Feb;78(2):375-394.
- Ohtsuka M, Yokota M, Kodama I, Yamada K, Shibata S. New generation dihydropyridine calcium entry blockers: in search of greater selectivity for one tissue subtype. *Gen Pharmacol* 1989;20(5):539-556.
- Monica ML, Hesse RJ, Messerli FH. The effect of a calcium-channel blocking agent on intraocular pressure. *Am J Ophthalmol* 1983 Dec;96(6):814.
- Abelson MB, Gilbert CM, Smith LM. Sustained reduction of intraocular pressure in humans with the calcium channel blocker verapamil. *Am J Ophthalmol* 1988 Feb;105(2):155-159.
- Goyal JK, Khilnani G, Sharma DP, Singh J. The hypotensive effect of verapamil eye drops on ocular hypertension. *Indian J Ophthalmol* 1989 Oct-Dec;37(4):176-178.
- Roth M, Eickelberg O, Kohler E, Erne P, Block LH. Ca²⁺ channel blockers modulate metabolism of collagens within the extracellular matrix. *Proc Natl Acad Sci USA* 1996 May;93(11):5478-5482.
- Erickson KA, Schroeder A, Netland PA. Verapamil increases facility of outflow in the human eye. *Exp Eye Res* 1995 Nov;61(5):565-567.
- Podos SM. The effect of cation ionophores on intraocular pressure. *Invest Ophthalmol* 1976 Oct;15(10):851-854.
- Green K, Kim K. Papaverine and verapamil interaction with prostaglandin E2 and (δ)-9-Tetrahydrocannabinol in the eye. *Exp Eye Res* 1977;24(2):207-212.
- Shayegan MR, Bolorian AA, Kianoush S. Comparative study of topical application of timolol and verapamil in patients with glaucoma within 6 months. *J Ocul Pharmacol Ther* 2009 Dec;25(6):551-553.
- Braunwald E. Mechanism of action of calcium-channel-blocking agents. *N Engl J Med* 1982 Dec;307(26):1618-1627.
- Abernethy DR, Schwartz JB. Calcium-antagonist drugs. *N Engl J Med* 1999 Nov;341(19):1447-1457.
- Eisenberg MJ, Brox A, Bestawros AN. Calcium channel blockers: an update. *Am J Med* 2004 Jan;116(1):35-43.
- Montanari P, Marangoni P, Oldani A, Ratiglia R, Raiteri M, Berardinelli L. Color Doppler imaging study in patients with primary open-angle glaucoma treated with timolol 0.5% and carteolol 2%. *Eur J Ophthalmol* 2001 Jul-Sep;11(3):240-244.
- Dettmann ES, Lüscher TF, Flammer J, Haefliger IO. Modulation of endothelin-1-induced contractions by magnesium/calcium in porcine ciliary arteries. *Graefes Arch Clin Exp Ophthalmol* 1998 Jan;236(1):47-51.
- Gaspar AZ, Flammer J, Hendrickson P. Influence of nifedipine on the visual fields of patients with optic-nerve-head diseases. *Eur J Ophthalmol* 1994 Jan-Mar;4(1):24-28.
- Gaspar AZ, Gasser P, Flammer J. The influence of magnesium on visual field and peripheral vasospasm in glaucoma. *Ophthalmologica* 1995;209(1):11-13.
- Gasser P, Flammer J. Short- and long-term effect of nifedipine on the visual field in patients with presumed vasospasm. *J Int Med Res* 1990 Jul-Aug;18(4):334-339.
- Beatty JF, Krupin T, Nichols PF, Becker B. Elevation of intraocular pressure by calcium channel blockers. *Arch Ophthalmol* 1984 Jul;102(7):1072-1076.
- Melena J, Santafé J, Segarra J. The effect of topical diltiazem on the intraocular pressure in betamethasone-induced ocular hypertensive rabbits. *J Pharmacol Exp Ther* 1998 Jan;284(1):278-282.
- Segarra J, Santafé J, Garrido M, Martinez de Ibarreta MJ. The topical application of verapamil and nifedipine lowers intraocular pressure in conscious rabbits. *Gen Pharmacol* 1993 Sep;24(5):1163-1171.
- Siegner SW, Netland PA, Schroeder A, Erickson KA. Effect of calcium channel blockers alone and in combination with antiglaucoma medications on intraocular pressure in the primate eye. *J Glaucoma* 2000 Aug;9(4):334-339.
- Netland PA, Grosskreutz CL, Fekete GT, Hart LJ. Color Doppler ultrasound analysis of ocular circulation after topical calcium channel blocker. *Am J Ophthalmol* 1995 Jun;119(6):694-700.
- Kelly SP, Walley TJ. Effect of the calcium antagonist nifedipine on intraocular pressure in normal subjects. *Br J Ophthalmol* 1988 Mar;72(3):216-218.

Effect of Topical Calcium Channel Blockers on Intraocular Pressure in Steroid-induced Glaucoma

28. Brubaker RF. The physiology of aqueous humor formation. In: Drance SM, Neufeld AH, editors. *Glaucoma: Applied Pharmacology in Medical Treatment*. Orlando: Grune and Stratton, Inc; 1984. p. 35-70.
29. Harino S, Riva CE, Petrig BL. Intravenous nicardipine in cats increases optic nerve head but not retinal blood flow. *Invest Ophthalmol Vis Sci* 1992 Sep;33(10):2885-2890.
30. Kohzuka T. Vasodilative effect of nicardipine hydrochloride on rabbit retinal microcirculation in vivo. *Folia Ophthalmol Jpn* 1984;35:877-882.
31. Nielson PJ, Nyborg NC. Calcium antagonist-induced relaxation of the prostaglandin-F₂ alpha response of isolated calf retinal resistance arteries. *Exp Eye Res* 1989 Mar;48(3):329-335.
32. Mikheytskaya IN, Kashintseva LT, Krizhanovsky GN, Kopp OP, Lipovetskaya EM. The influence of the calcium channel blocker verapamil on experimental glaucoma. *Int Ophthalmol* 2004 Mar;25(2):75-79.
33. Hiroishi G, Kobayashi S, Nishimura J, Inomata H, Kanaide H. Differential effects of diltiazem and nitroglycerin on cytosolic Ca²⁺ concentration and on force in the bovine ophthalmic artery. *Invest Ophthalmol Vis Sci* 1996 Dec;37(13):2612-2623.
34. Santafè J, Martínez de Ibarreta MJ, Segarra J, Melena J. A long-lasting hypotensive effect of topical diltiazem on the intraocular pressure in conscious rabbits. *Naunyn-Schmiedeberg Arch Pharmacol* 1997 May;355(5):645-650.
35. Yu DY, Su EN, Cringle SJ, Alder VA, Yu PK, DeSantis L. Systemic and ocular vascular roles of the antiglaucoma agents beta-adrenergic antagonists and Ca²⁺ entry blockers. *Surv Ophthalmol* 1999 Jun;43 Suppl 1:214S-222S.
36. Payne LJ, Slagle TM, Cheeks LT, Green K. Effect of calcium channel blockers on intraocular pressure. *Ophthalmic Res* 1990;22(6):337-341.
37. Sears M, Caprioli J, Kazuyoshi K, Bauscher L. A mechanism for the control of aqueous humor formation. In: Drance SM, Neufeld AH. *Glaucoma: Applied Pharmacology in Medical treatment*. Orlando: Grune and Stratton, Inc; 1984. p. 303-324.
38. Erickson KA, Schroeder A, Netland PA. Verapamil increases outflow facility in the human eye. *Exp Eye Res* 1995 Nov;61(5):565-567.
39. Mooshian ML, Leonardi LM, Schooley GL, Erickson K, Greiner JV. One-drop study to evaluate safety and efficacy of an ophthalmic calcium channel blocker, verapamil, in subjects with elevated intraocular pressure. *Invest Ophthalmol Vis Sci* 1993;34:924.